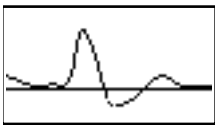
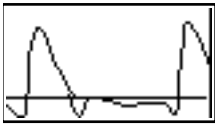
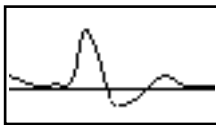



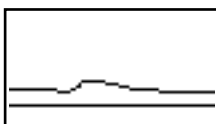






Reason Ulceration
Outcome Stenosis severe, Occlusion

Right		Left
<div>1301.00</div> <div></div> <div>Good</div>	Brachial	
<div></div> <div></div> <div>Good</div>	Common Femoral	<div>Good</div> <div></div>
	High Thigh	
	Low Thigh	
<div></div> <div></div> <div>Good</div>	Popliteal	<div>Weak</div> <div></div>
	High Calf	
<div></div> <div></div> <div>Good</div>	Peroneal	<div>Weak</div> <div></div>
<div></div> <div></div> <div>Good</div>	Anterior Tibial	<div>Weak</div> <div>600.46</div> <div></div>
<div></div> <div></div> <div>Good</div> <div>1200.92</div>	Posterior Tibial	<div>Weak</div> <div></div>
	Dorsalis Pedis	
	Toe Pressure	
<div>Foot Flex</div> <div>1100.85</div>	Post Exercise	

Notes

BILATERAL LOWER LIMB ARTERIAL PRESSURES & WAVEFORMS ASSESSMENT

Patient scanned previously on the 26/08/2023 with a detailed assessment of the left lower limb

RIGHT:

Good biphasic and triphasic waveforms in the right common femoral, popliteal, posterior tibial, peroneal and anterior tibial arteries.

Assessed by Ranit Shail, MCVS

Printed on 24/07/2024 at 4:48 pm

Checked by

Please note, this is a technical report to be interpreted by a medical professional. If you are a patient reading the report and require further help, please discuss the report with the person who referred you for the examination.

Patient **Jayne Lemon**NHS No **482 044 9559**D.O.B. **25/12/1963**Patient Ref **938510**

Right resting ABPI is within normal limits, with no significant reduction in systolic ankle Doppler pressure observed following a one minute exercise challenge.

LEFT:

Good triphasic waveform in the left common femoral artery.

Severe stenosis identified in the distal popliteal artery with weak monophasic waveform and velocity change from 25 - 103cm/s.

Weak monophasic waveforms in the posterior tibial, peroneal and anterior tibial arteries

Left resting ABPI is significantly reduced.

Assessed by **Ranit Shail, MCVS**

Printed on 24/07/2024 at 4:48 pm

Checked by _____